# Central Zone

- Very few prostate cancers manifest in the central zone.
- Base of the prostate behind the transition zone and surrounds **ejaculatory ducts**



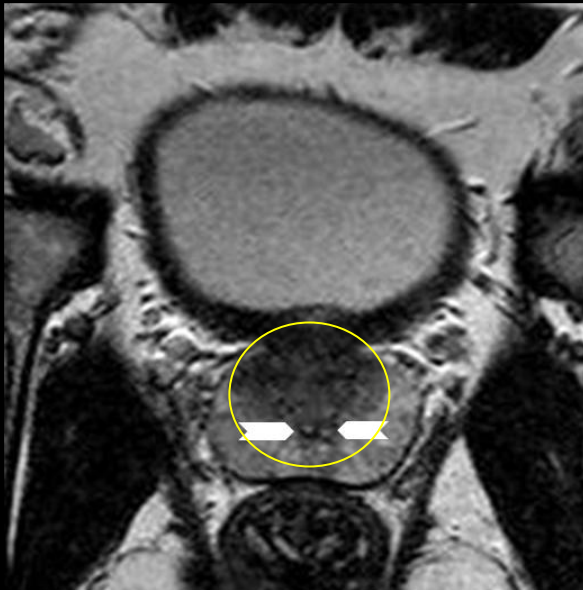

Ducts



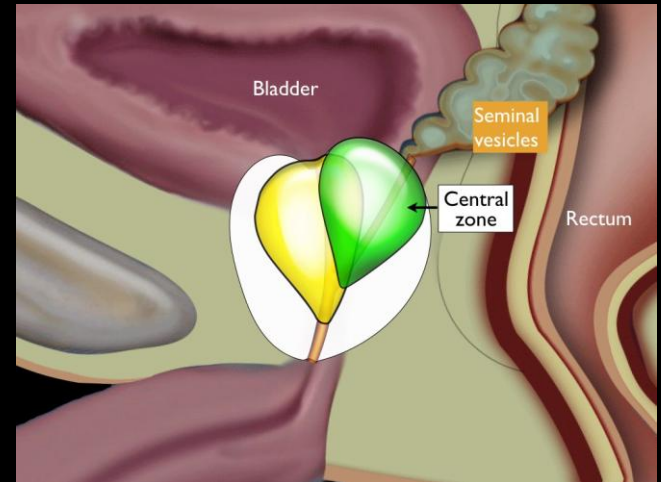

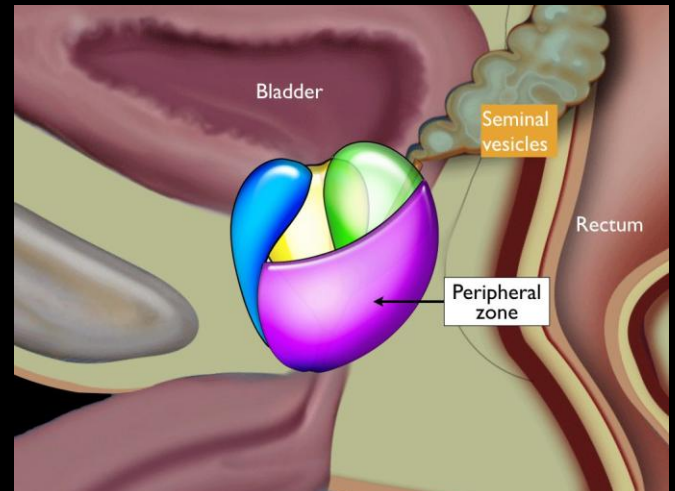

# Central Zone



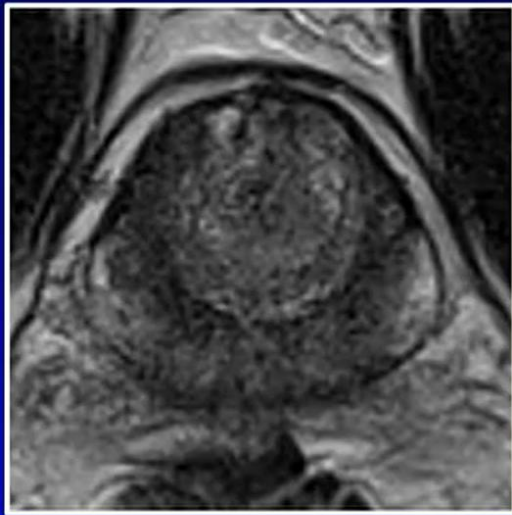

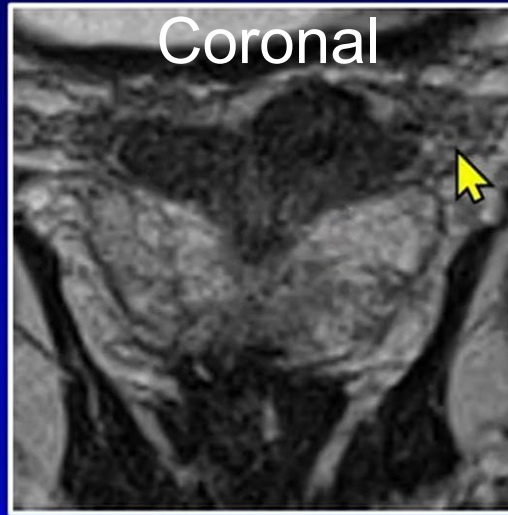

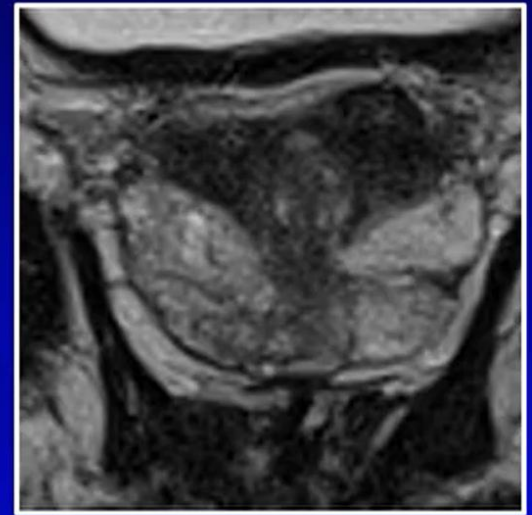

- Can look bad: T2 dark
- Look for symmetry and location
- Look for fan shape on coronal images.

# Normal Central Zone

